

Ultra-widefield retinal and choroidal vascular architecture in mild cognitive impairment and normal cognition

Suzanna Joseph BS, Alice Haystead, Cason B. Robbins, MD, Adam Threlfall PhD, Tom J. MacGillivray PhD, Sandra Stinnett DrPH, Dilraj S. Grewal MD FASRS, Sharon Fekrat MD FASRS

INTRODUCTION

- Mild cognitive impairment (MCI) is currently a clinical diagnosis¹
- Referral clinic studies have found that MCI patients progress to AD at rates of 10-15% per year^{2,3}
- Exploratory studies using optical coherence tomography angiography have reported alterations in the retinal capillary plexus vessel density and attenuation of the retinal nerve fiber layer but the results are mixed^{4,5,6}

PURPOSE

To evaluate retinal and choroidal vasculature and structure in individuals with mild cognitive impairment using ultra-widefield (UWF) imaging

METHODS

- Scanning laser ophthalmoscopy (SLO) (California, Optos Inc, Marlborough, MA) was used to obtain UWF fundus color images
- Vasculature Assessment Platform for Images of the Retina (VAMPIRE) software was used to analyze the images
- Measured metrics included vessel width gradient, vessel width intercept, large vessel choroidal vascular density, vessel tortuosity, and vessel fractal dimension.

RESULTS

- One hundred thirty-one eyes of 82 MCI patients and 231 eyes of 133 cognitively normal participants from the Eye Multimodal Imaging in Neurodegenerative Disease (iMIND) database.
- Arteriolar and venular width gradients were less negative in MCI patients compared to controls (p < 0.001, p = 0.027)
 - Decreased rates of vessel thinning towards the periphery in MCI participants
- Arteriolar and venular width intercepts were smaller in MCI patients compared to controls (p < 0.001, p = 0.017))
 - Overall thinner vasculature in MCI participants
- The efCVI was greater in MCI patients compared to controls (p = 0.025).
 - greater vascular area vs. total choroidal area in MCI participants

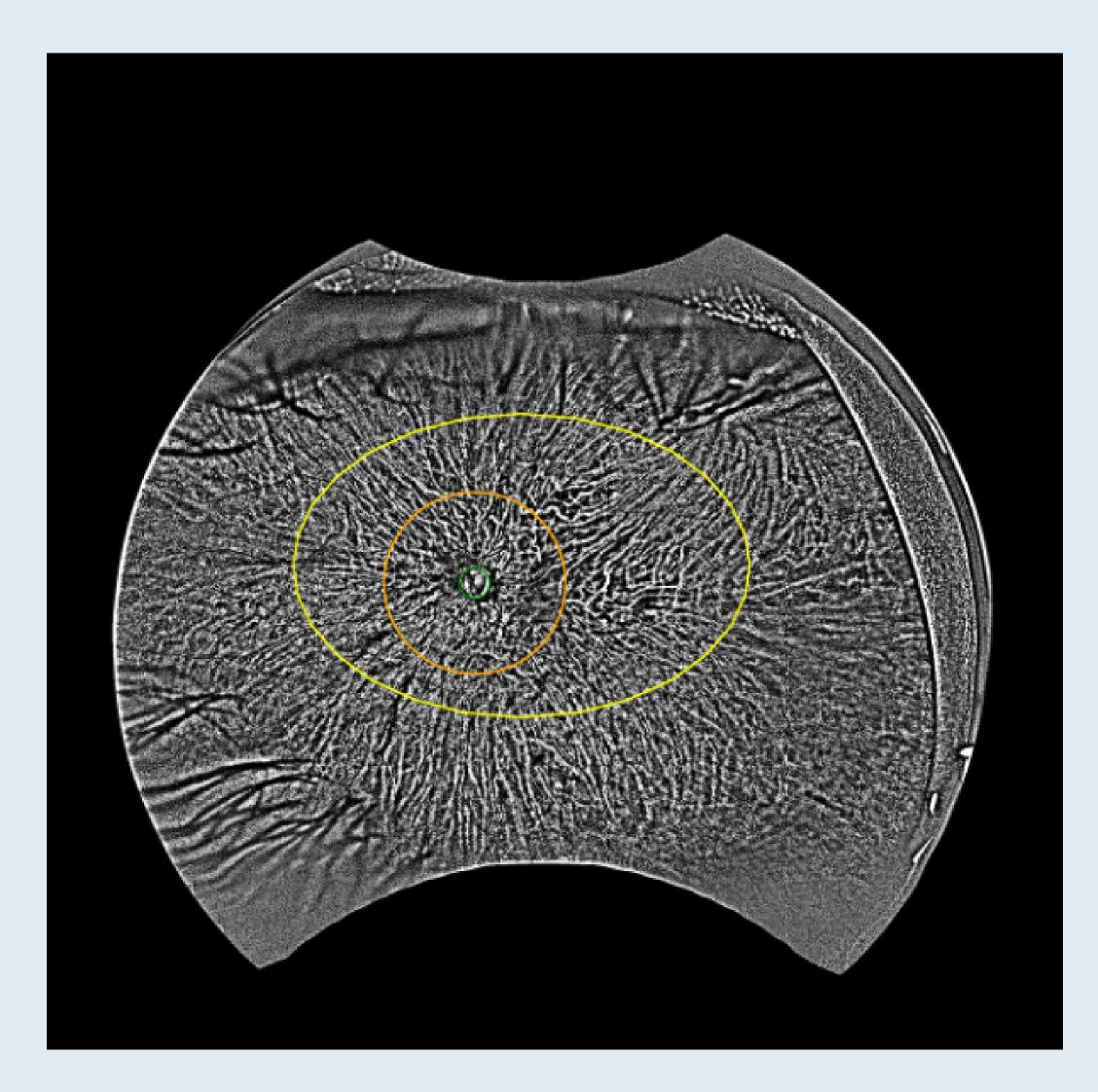

CONCLUSION

- When compared to controls with normal cognition
 - MCI patients had thinner retinal vasculature manifested in both the retinal arteries and in the veins
 - In MCI, these thinner arteries and veins attenuated at a lower rate when traveling towards the periphery
 - MCI patients also had increased choroidal vascular density

FINANCIAL DISCLOSURES

- The Optos California scanning laser ophthalmoscope was a loaner provided by Optos Inc.
- Optos Inc also provided some research support to allow image analysis.

SOURCES

- 1.) Sanford AM. Mild Cognitive Impairment. *Clin Geriatr Med* 2017; 33: 325-337. 20170517. DOI: 10.1016/j.cger.2017.02.005.
- 2.) Petersen RC, Smith GE, Waring SC, et al. Mild cognitive impairment: clinical characterization and outcome. *Arch Neurol* 1999; 56: 303-308. DOI: 10.1001/archneur.56.3.303.
- 3.) Tierney MC, Szalai JP, Snow WG, et al. Prediction of probable Alzheimer's disease in memory-impaired patients: A prospective longitudinal study. *Neurology* 1996; 46: 661-665. DOI: 10.1212/wnl.46.3.661.
- 4.) Wang X, Zhao Q, Tao R, et al. Decreased Retinal Vascular Density in Alzheimer's Disease (AD) and Mild Cognitive Impairment (MCI): An Optical Coherence Tomography Angiography (OCTA) Study. *Front Aging Neurosci* 2020; 12: 572484. 20210115. DOI: 10.3389/fnagi.2020.572484.
- 5.) Wu J, Zhang X, Azhati G, et al. Retinal microvascular attenuation in mental cognitive impairment and Alzheimer's disease by optical coherence tomography angiography. *Acta Ophthalmol* 2020; 98: e781-e787. 20200309. DOI: 10.1111/aos.14381.
 6.) Santos CY, Johnson LN, Sinoff SE, et al. Change in retinal structural anatomy during the preclinical stage of Alzheimer's disease. *Alzheimers Dement (Amst)* 2018; 10: 196-209. 20180207. DOI: 10.1016/j.dadm.2018.01.003.